LE LABYRINTHE MÉMBRANEUX.

VUE LATÉRALE

Crânial  
↑  
↳ Ventral



VUE MÉDIALE

Crânial  
↑  
↳ Dorsal



LE LABYRINTHE POSTÉRIEUR

SYSTÈME ENDOLYMPHATIQUE

UTRICULE



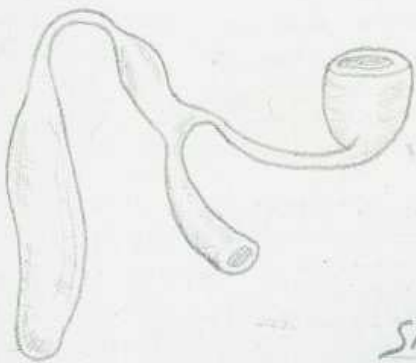

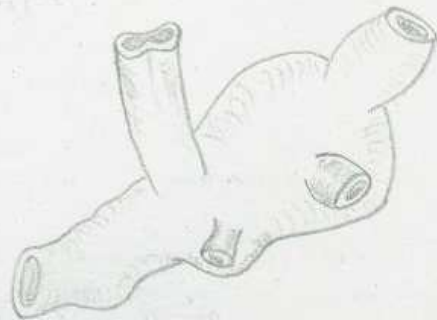

SACCULE

